MI

Medisight Imaging & Diagnostics
Digital X-ray · Ultrasound · CT · MRI

Prabhat Road, Lane 7, Erandwane, Pune 411004
Tel: +91 20 2567 3300
imaging@medisight.example

X-RAY CHEST PA VIEW

Patient Name	**: Ms. Ananya Bose**	Accession No.	: MI-XR-26-07143
Age / Sex	: 26 Y / Female	Modality	: Digital radiography (DR)
Patient ID	: GMS-10242	Study Date	: 14/07/2026
Referred By	: Dr. Farhan Ali	Reported	: 14/07/2026 01:30 PM

CLINICAL DETAILS

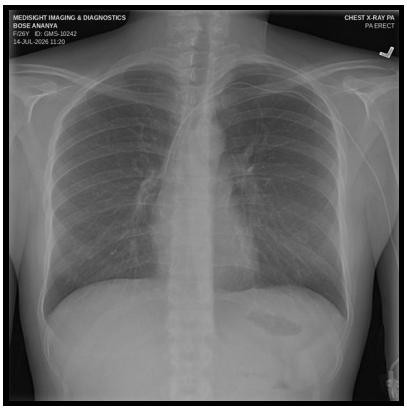
Recurrent wheeze, worse at night.

FINDINGS

Lungs well expanded and clear. No hyperinflation. Heart, hila and diaphragm normal.

IMPRESSION

1. **Normal chest radiograph.**



Key image

Kindly correlate clinically. Not valid for medico-legal purposes.

Dr. Prasad Gokhale
MD (Radio-diagnosis), Consultant Radiologist